



PATIENT PRESENTING CLINICAL SIGNS

Kora Lewis History: Weight loss and diarrhea.

SPECIES Physical Examination: N/A.

Canine Urinalysis: N/A.

CBC: N/A.

BREED Serum Biochemistry: N/A.

Huskey Mix Radiographic Findings: N/A.

SEX

FS

AGE

8 years

WEIGHT

53 #

INTERPRETED BY

Remo Lobetti, BVSc,
MMedVet (Med), PhD,
Dipl. ECVIM

ULTRASONOGRAPHIC EXAMINATION OF THE ABDOMEN

Urinary System

Full urinary bladder with a normal appearance and thickness of the wall. Normal anechoic urine with no sediment or uroliths evident.

Normal trigone area, proximal urethra, and iliac blood vessels.

Normal iliac lymph nodes. Ureters not visualized.

Normal renal size with increased echogenic appearance, loss of cortico-medullary differentiation, and normal capsule and pelvis.

Adrenal Glands

Poorly visualized but appear to be of normal shape, echogenic appearance, size, and position.

Spleen

Normal size and echogenic appearance. Large mottled echogenic mass with smaller irregular parenchymal hypoechogenic nodules some resulting in distortion of the overlying capsule.

Liver

Normal size, echogenic appearance and portal markings. Multiple irregular hypoechogenic parenchymal nodules. Small gall bladder containing normal anechoic bile. Normal appearance and thickness of the gall bladder wall. Normal bile duct.

Gastrointestinal

Normal appearance of the stomach, small intestine, ileo-cecal junction, and colon with no loss of layering, normal wall thickness and peristaltic activity, and no distension of the lumen.

Pancreas

Poorly visualized but appears to be of normal size and echogenic appearance with normal echogenic appearance of the mesentery and fat surrounding the pancreas.

INVOICE

302723

DATE

2/2/22

IMAGING PERFORMED BY

Dr Ukachi Ugorji, DVM

HOSPITAL NAME

Craig Road Animal
Hospital

REFERRING VET

Dr Ukachi Ugorji, DVM



PATIENT *Free Abdomen*

Kora Lewis No mesenteric lymphadenomegaly.
Moderate amount of cellular ascites.

SPECIES

Canine

BREED

Huskey Mix

SEX

FS

AGE

8 years

WEIGHT

53 #

INTERPRETED BY

Remo Lobetti, BVSc,
MMedVet (Med), PhD,
Dipl. ECVIM

IMAGING PERFORMED BY

Dr Ukachi Ugorji, DVM

HOSPITAL NAME

Craig Road Animal
Hospital

REFERRING VET

Dr Ukachi Ugorji, DVM

INVOICE

302723

DATE

2/2/22

ULTRASONOGRAPHIC FINDINGS

Primary Findings:

- Splenic mass and nodules.
- Hepatic nodules.
- Ascites.

Secondary Findings:

- Age-related renal changes.

INTERPRETATION OF THE FINDINGS & FURTHER RECOMMENDATIONS

With the appearance of the spleen and liver and presence of cellular ascites, the most likely diagnosis would be metastatic neoplasia and most probably hemangiosarcoma.

Further assessment that could be considered would be CBC, 3-view thoracic radiographs, analysis of the ascites fluid, and FNA cytology of the splenic mass and hepatic nodules.

At this point palliative therapy would be indicated.



PATIENT IMAGES

Kora Lewis **Spleen**

SPECIES

Canine

BREED

Husky Mix

SEX

FS

AGE

8 years

WEIGHT

53 #



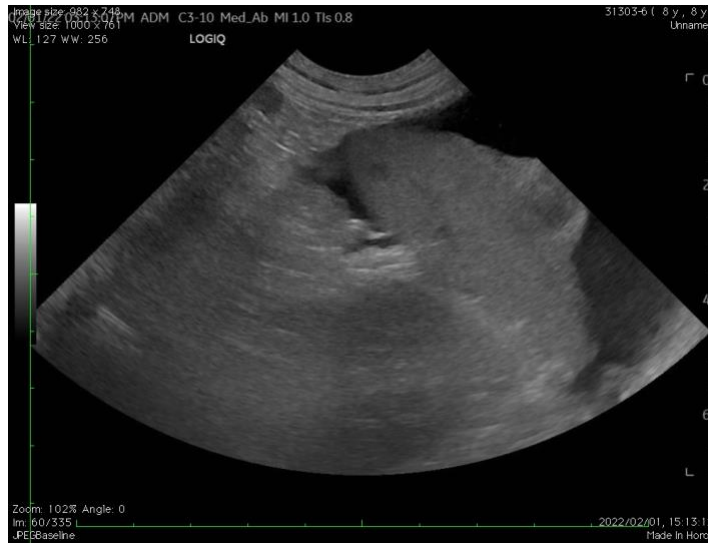

Liver



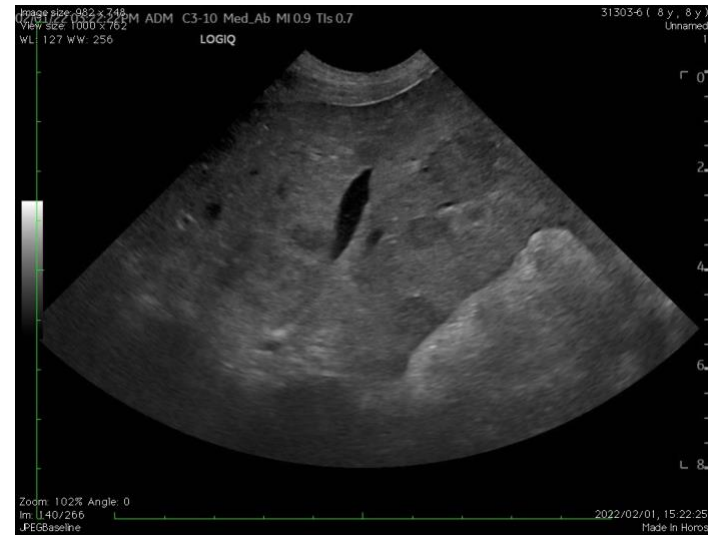

INTERPRETED BY

Remo Lobetti, BVSc,
MMedVet (Med), PhD,
Dipl. ECVIM

IMAGING PERFORMED BY

Dr Ukachi Ugorji, DVM

HOSPITAL NAME

Craig Road Animal
Hospital

REFERRING VET

Dr Ukachi Ugorji, DVM

INVOICE

302723

DATE

2/2/22

The information and recommendations provided are based on the images presented by the referring veterinarian. No evaluation can be communicated regarding pathology that was not visible in the image/video clips provided.

Thank you for this referral. If the clinical or image interpretation does not parallel your findings or if I can be of any further assistance, please contact me.

Remo Lobetti, BVSc, MMedVet (Med), PhD, Dipl. ECVIM (Internal Medicine)
rlobetti@mweb.co.za